# Stomach and Associated Structures



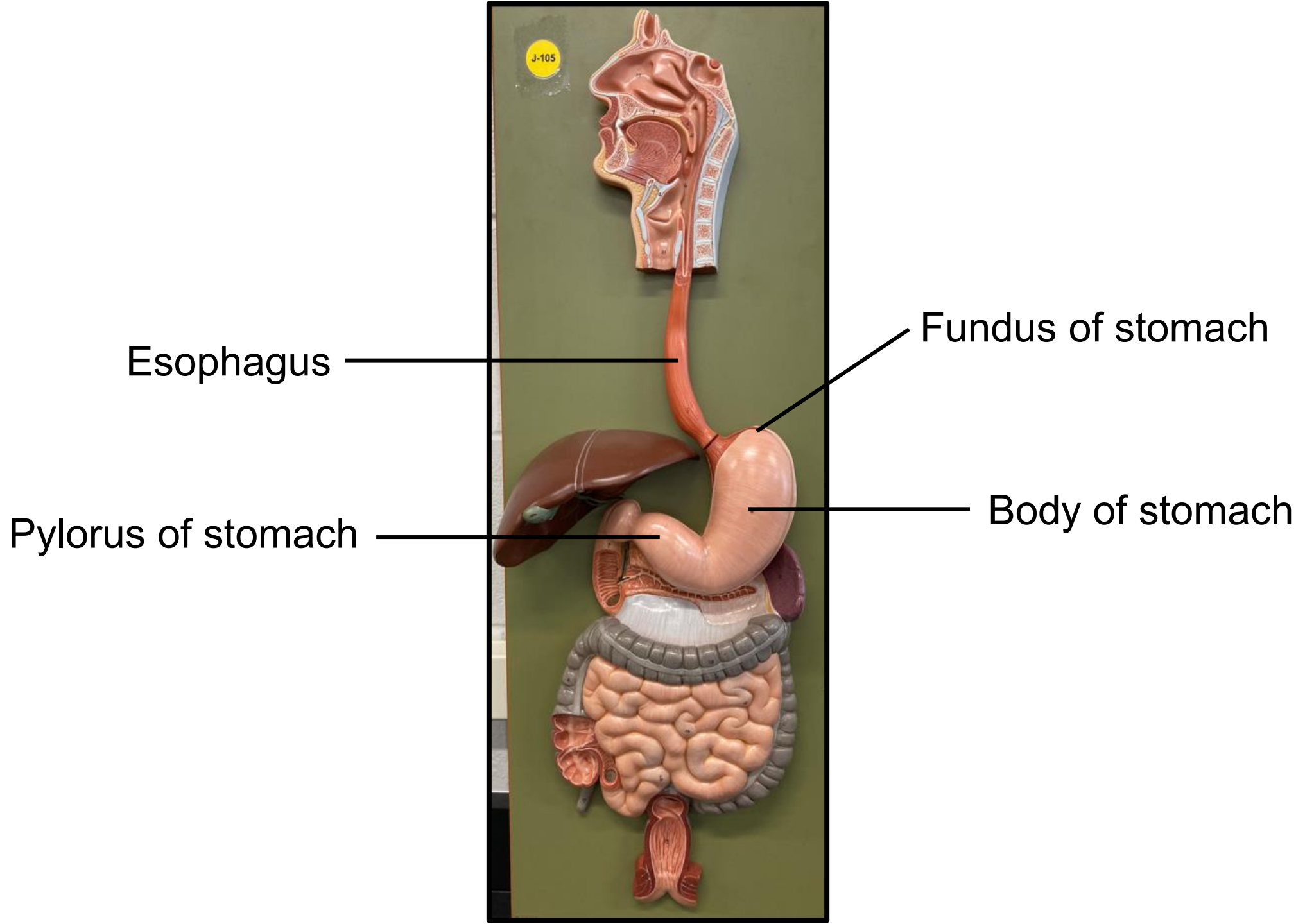

# Stomach and Associated Structures



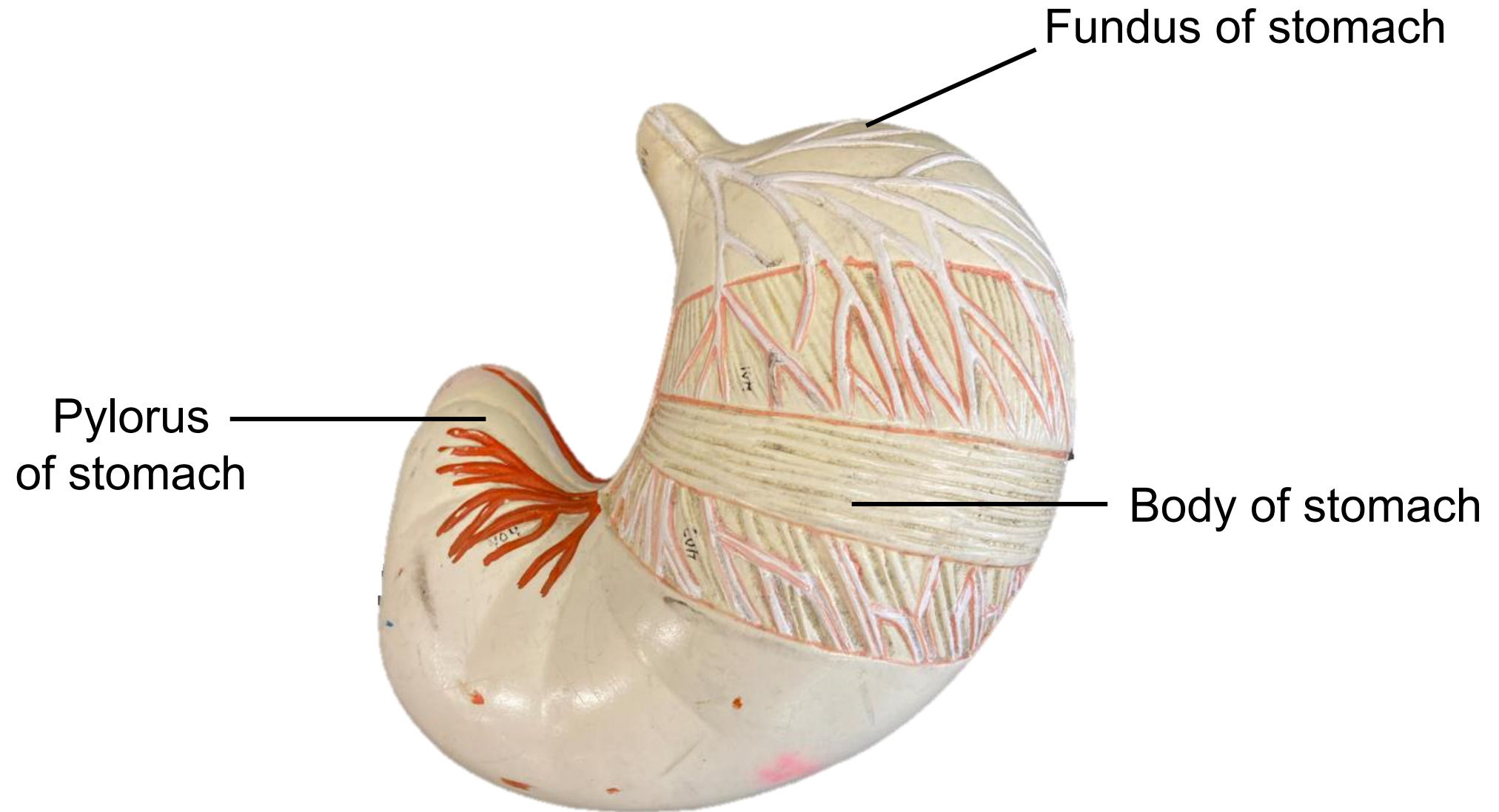

## Stomach and Associated Structures

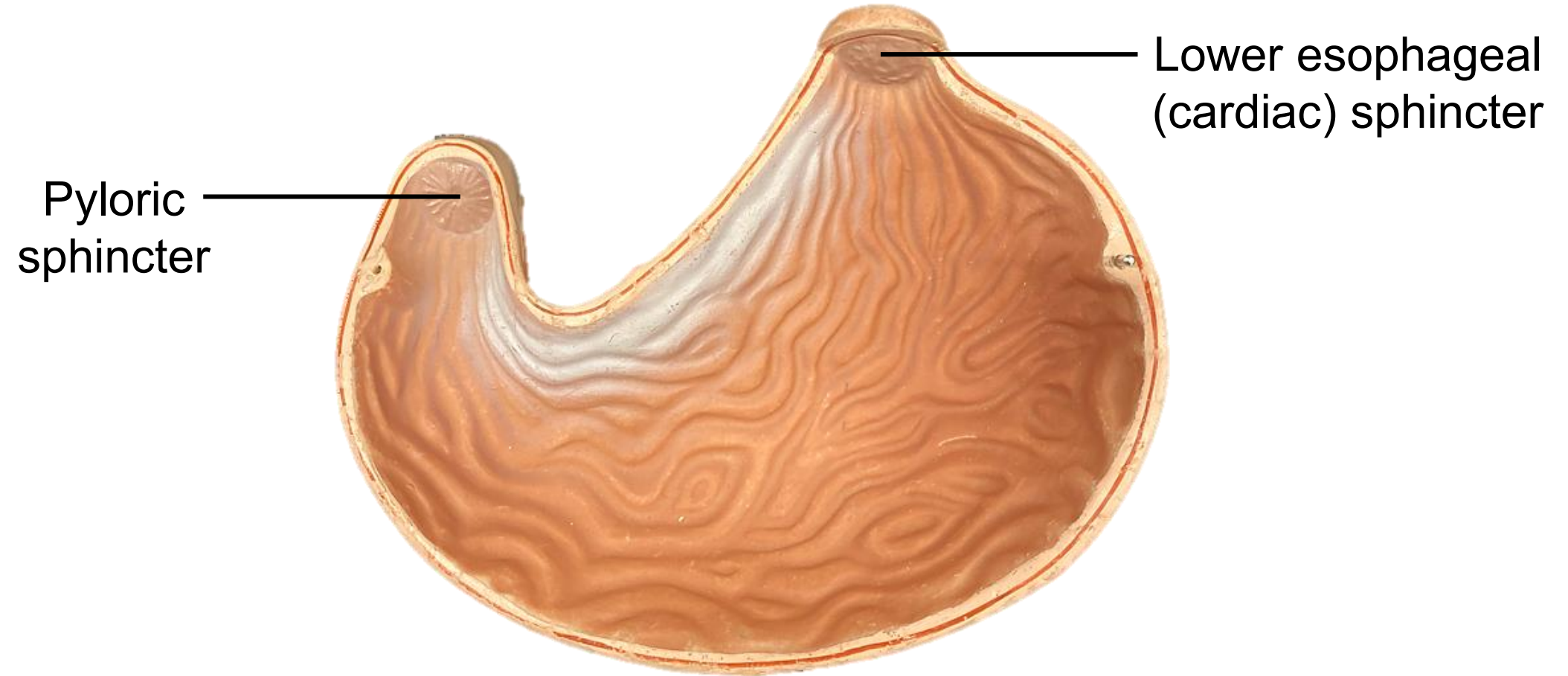

# Salivary Glands

Parotid gland

Submandibular  
gland

Sublingual gland

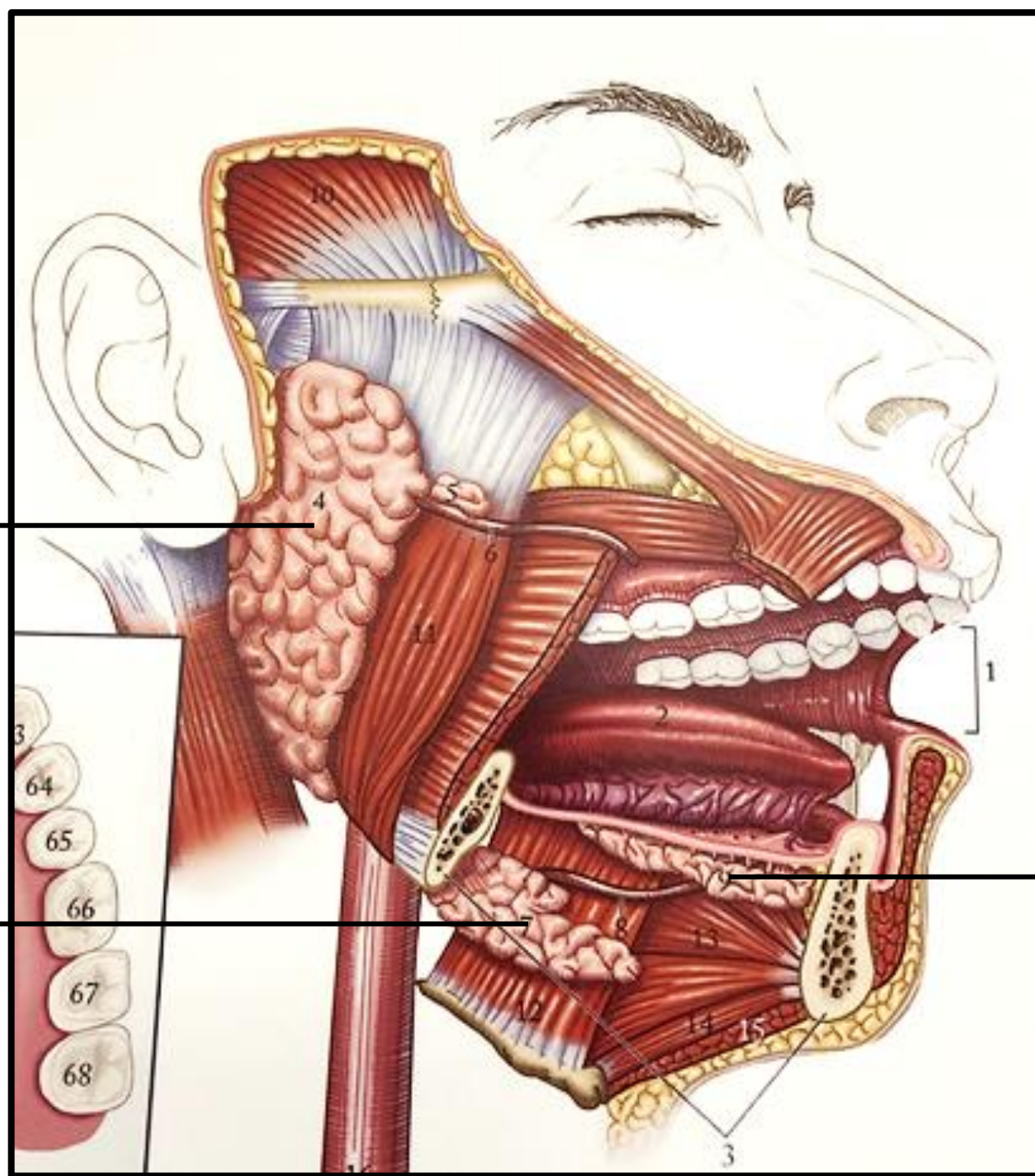

# Salivary Glands



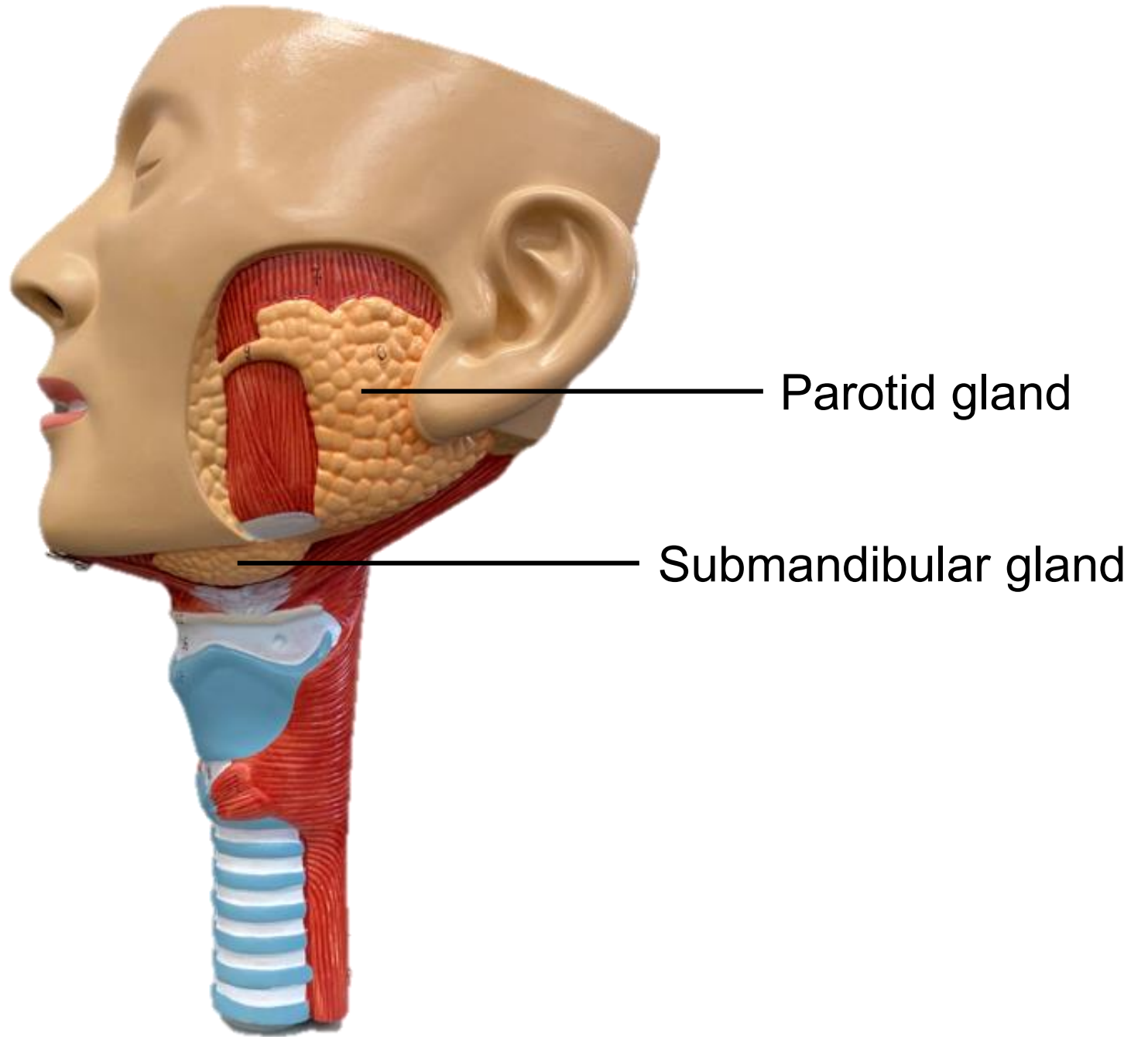

# Salivary Glands

Submandibular gland

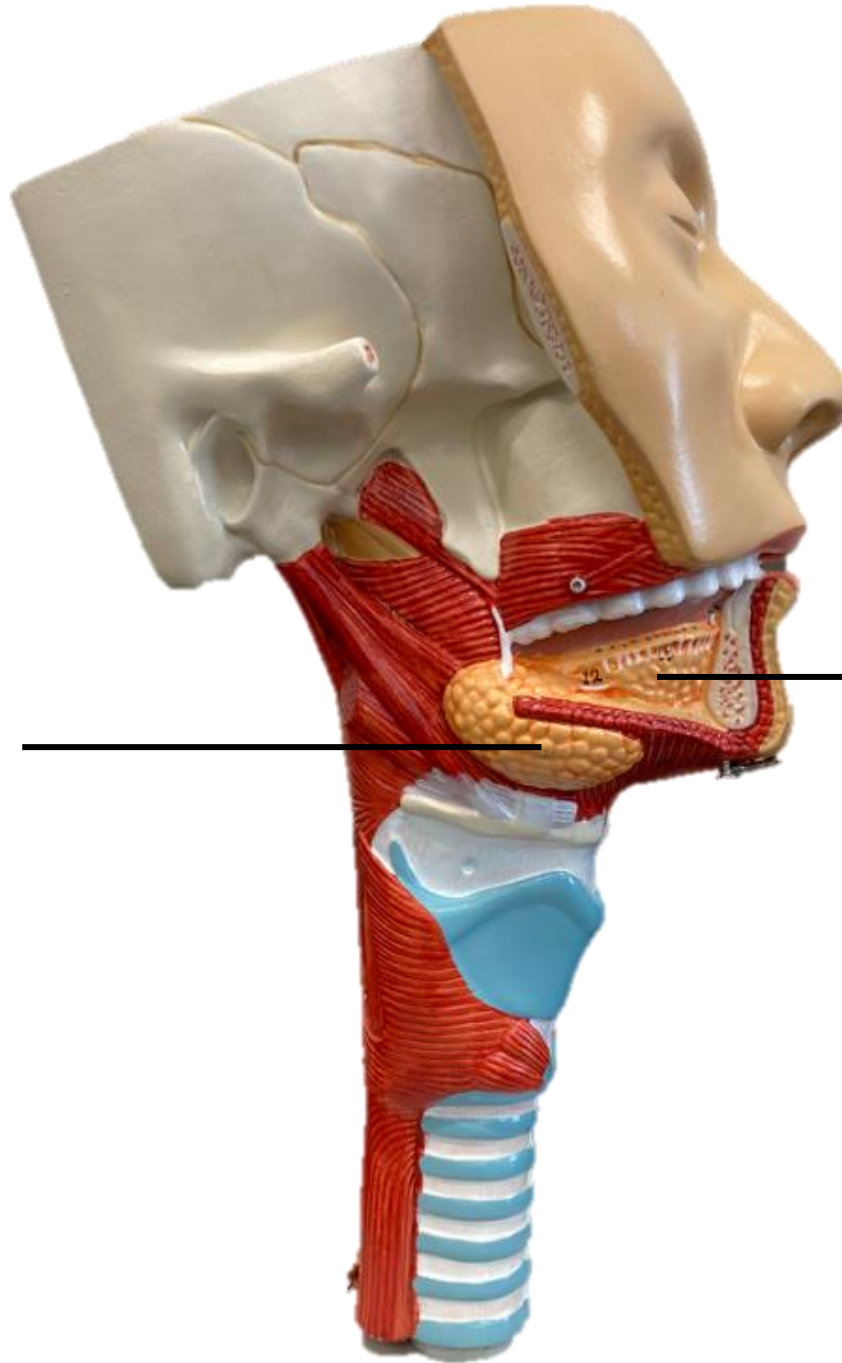

Sublingual gland

# Small Intestine and Associated Structures

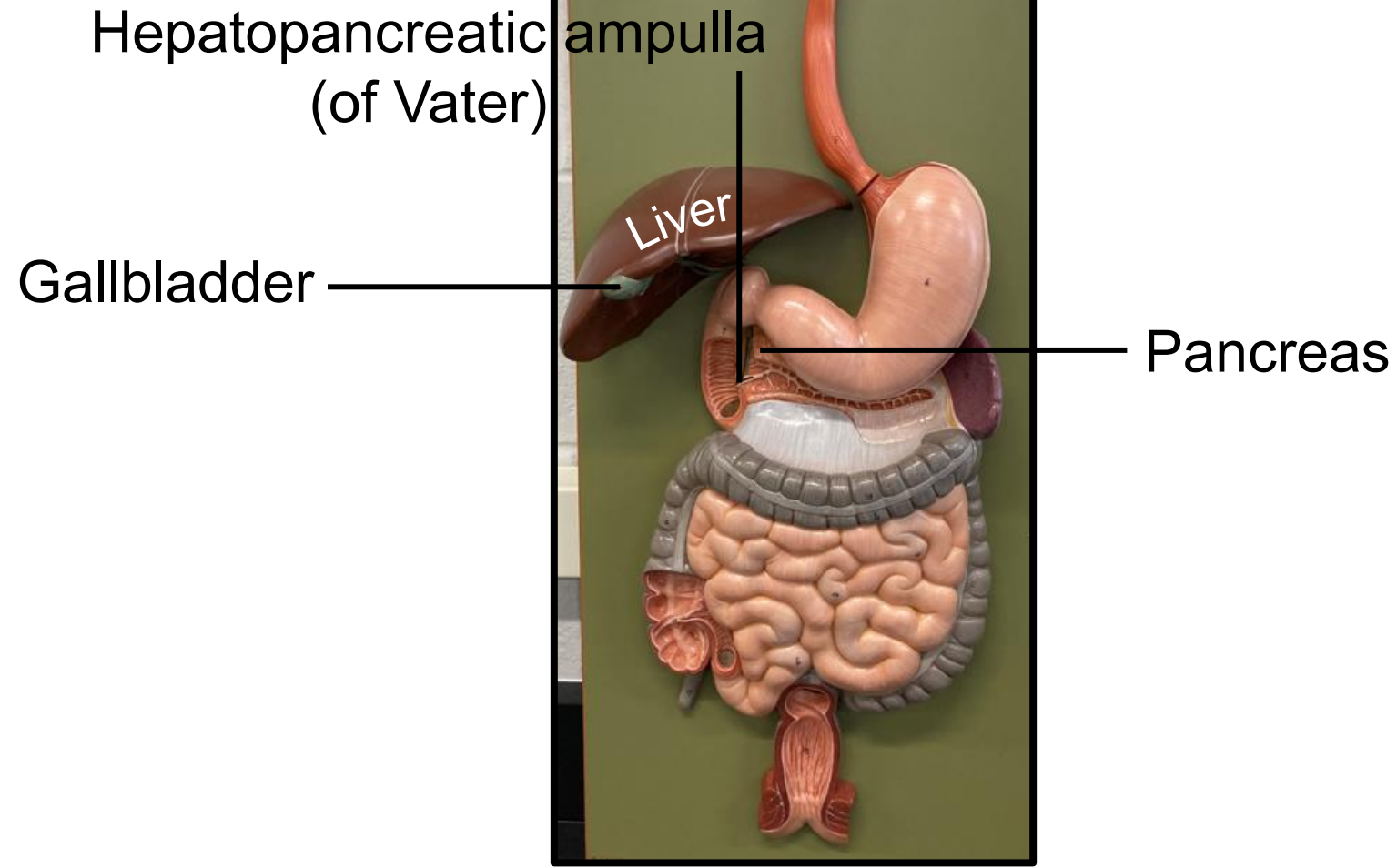

# Small Intestine and Associated Structures



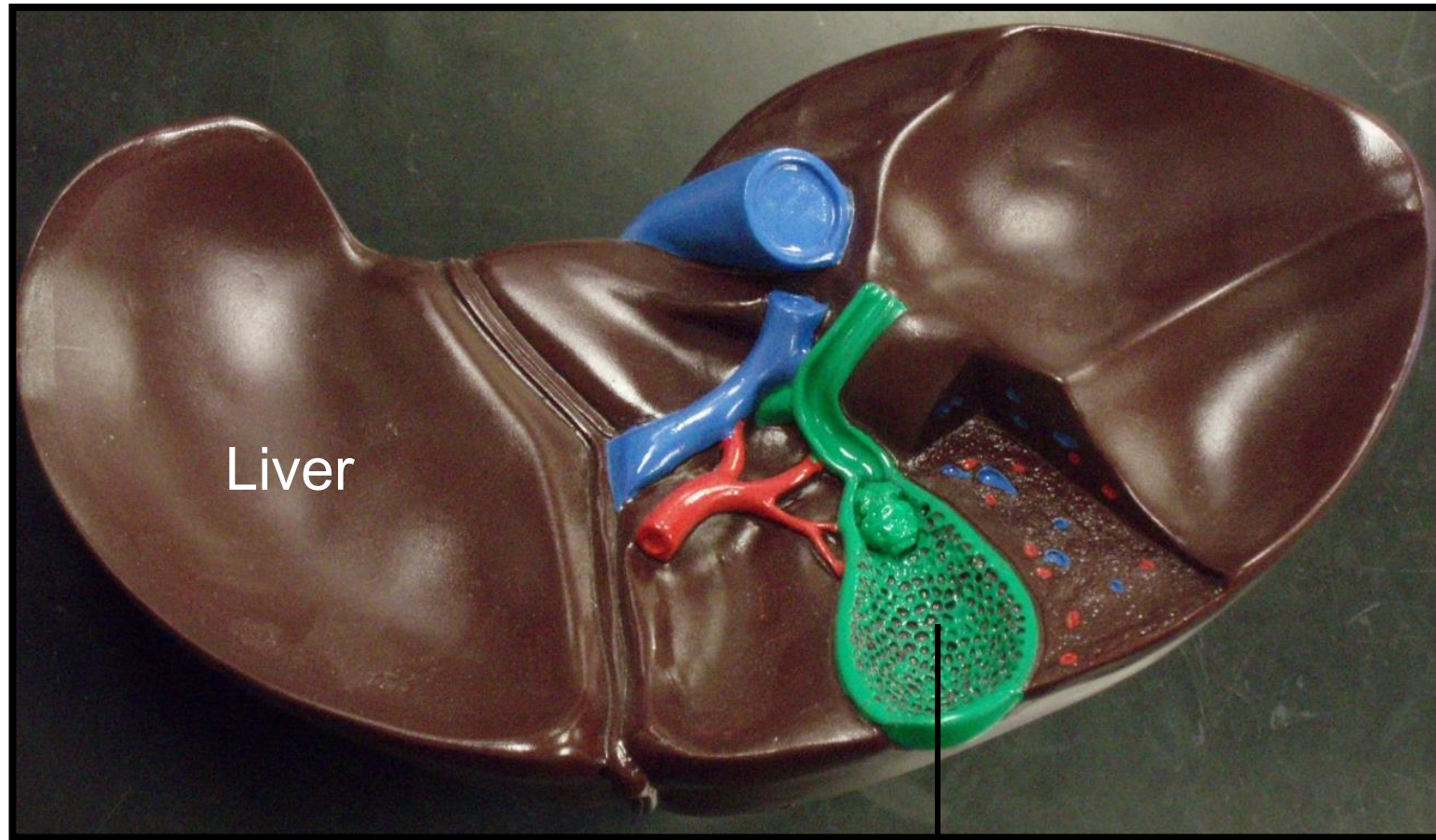

Liver

Gallbladder

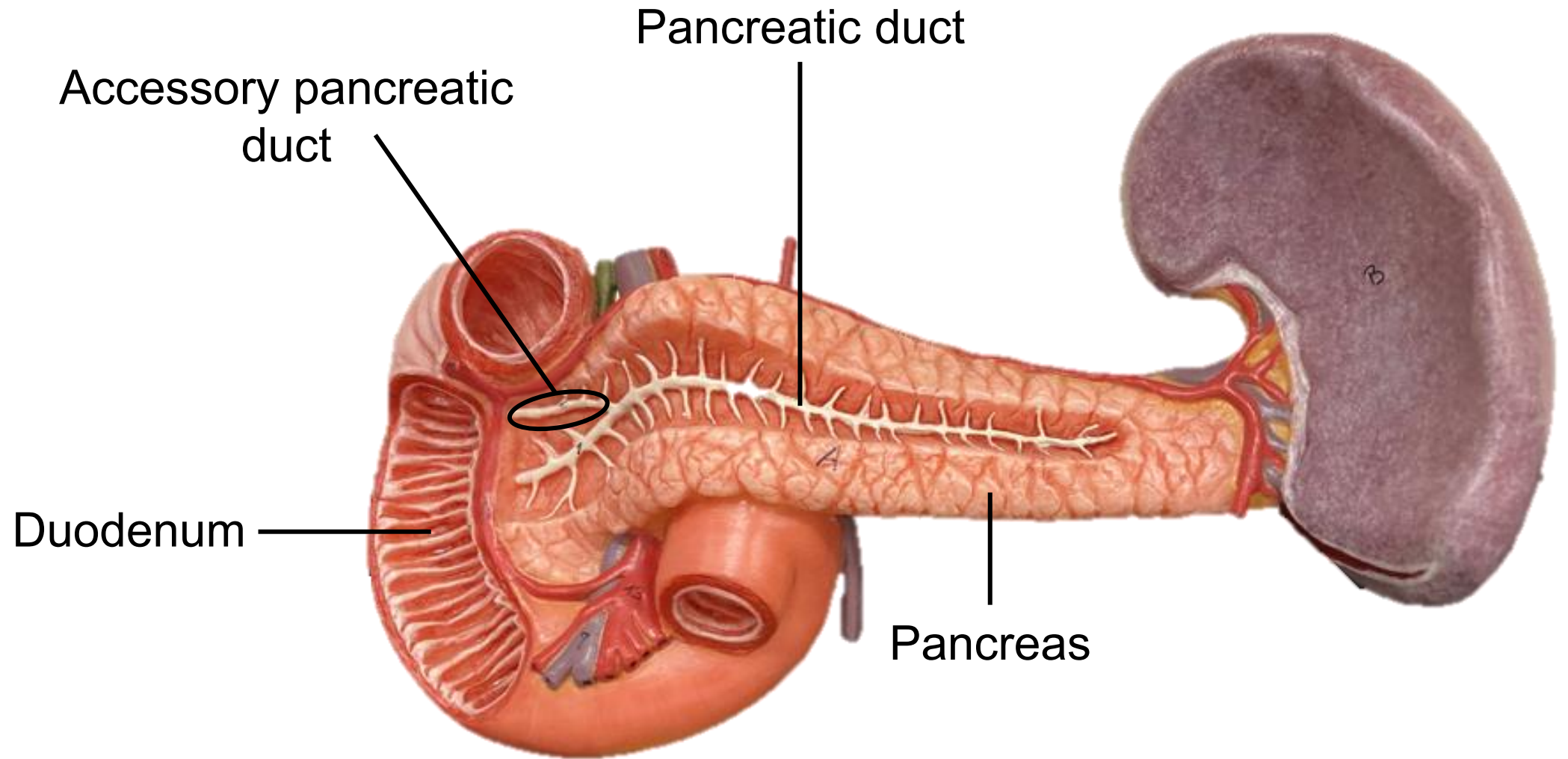

Small Intestine and Associated Structures

# Small Intestine and Associated Structures

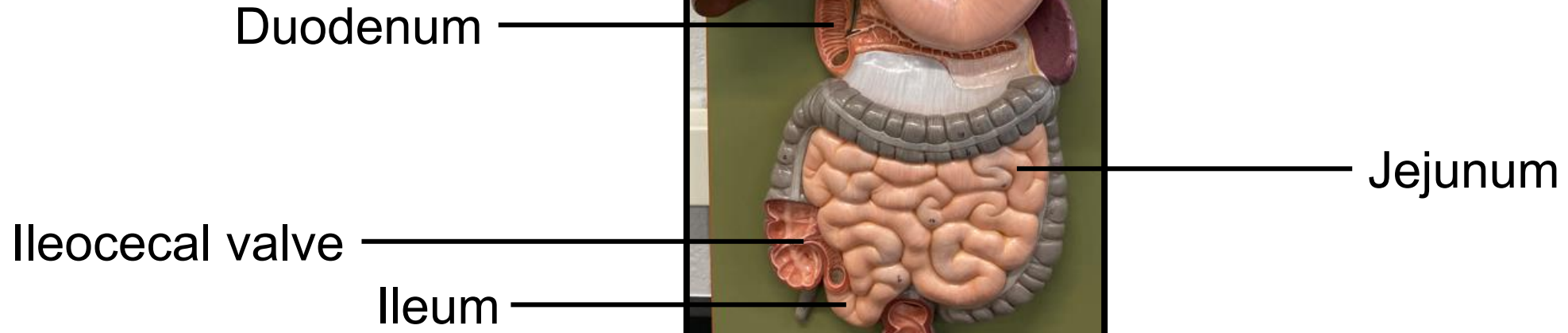

# Small Intestine and Associated Structures



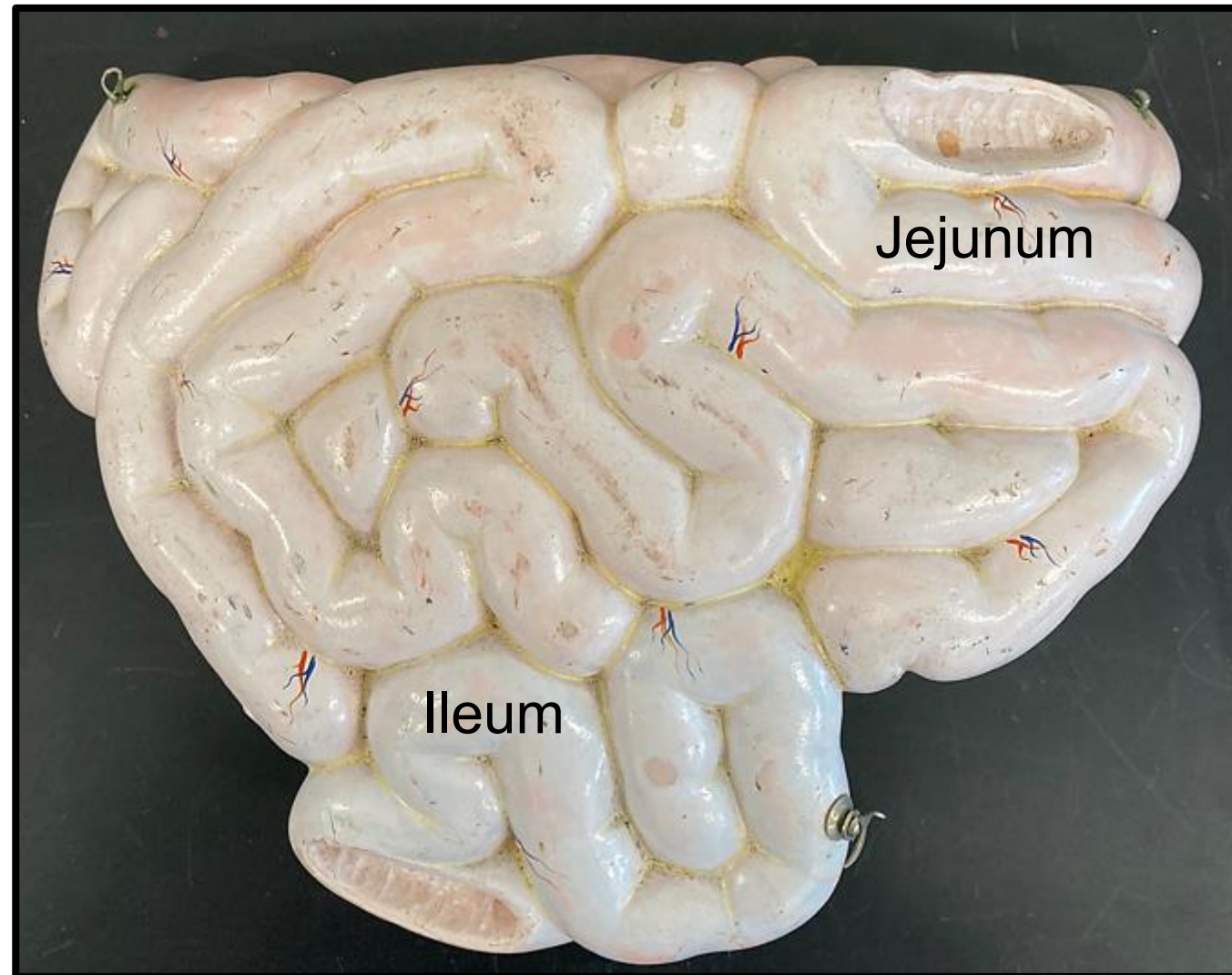

Ileocecal valve

Ileum

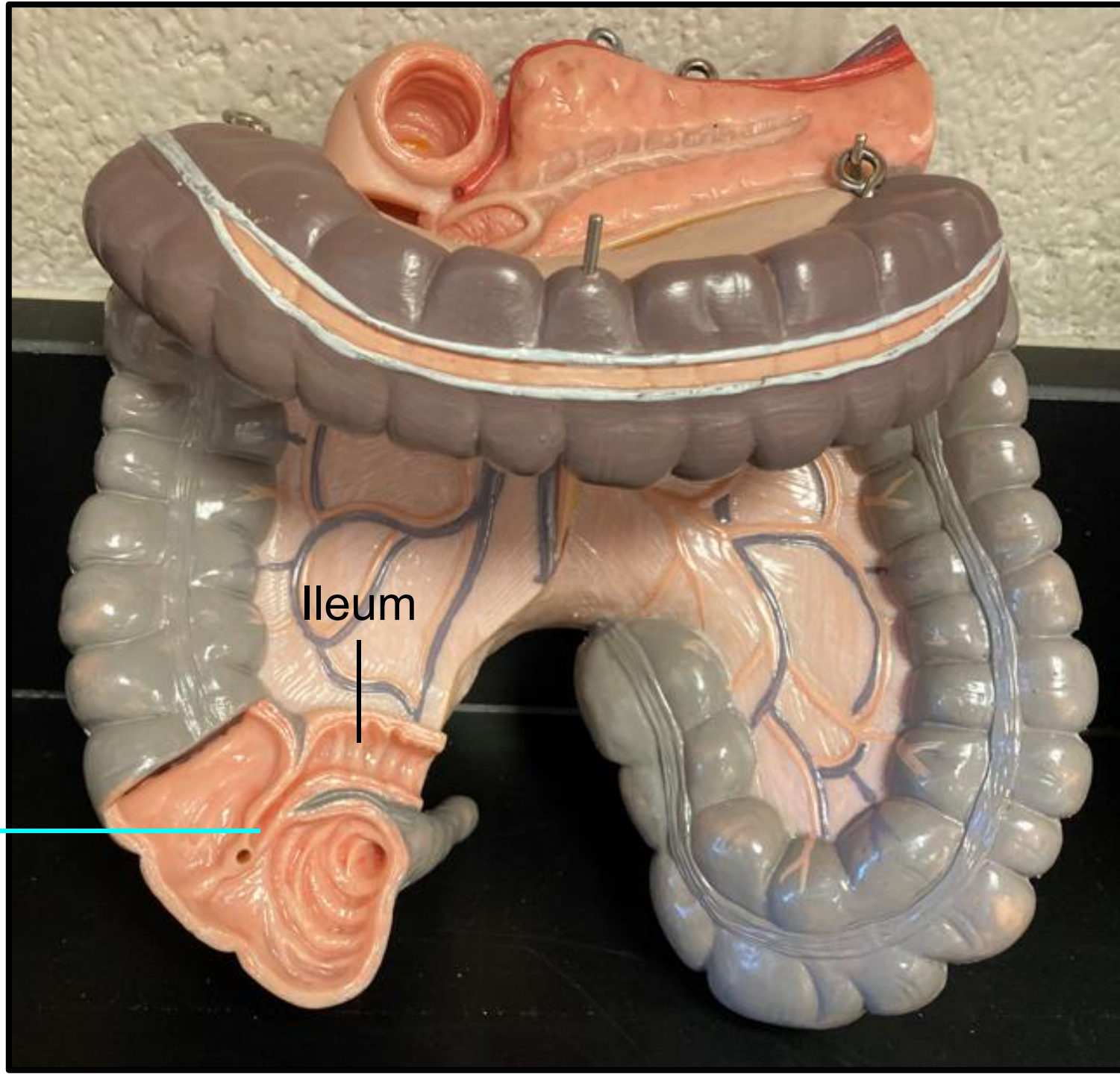

# Small Intestine and Associated Structures

Blood capillary network  
of villus

Villus

Lacteal





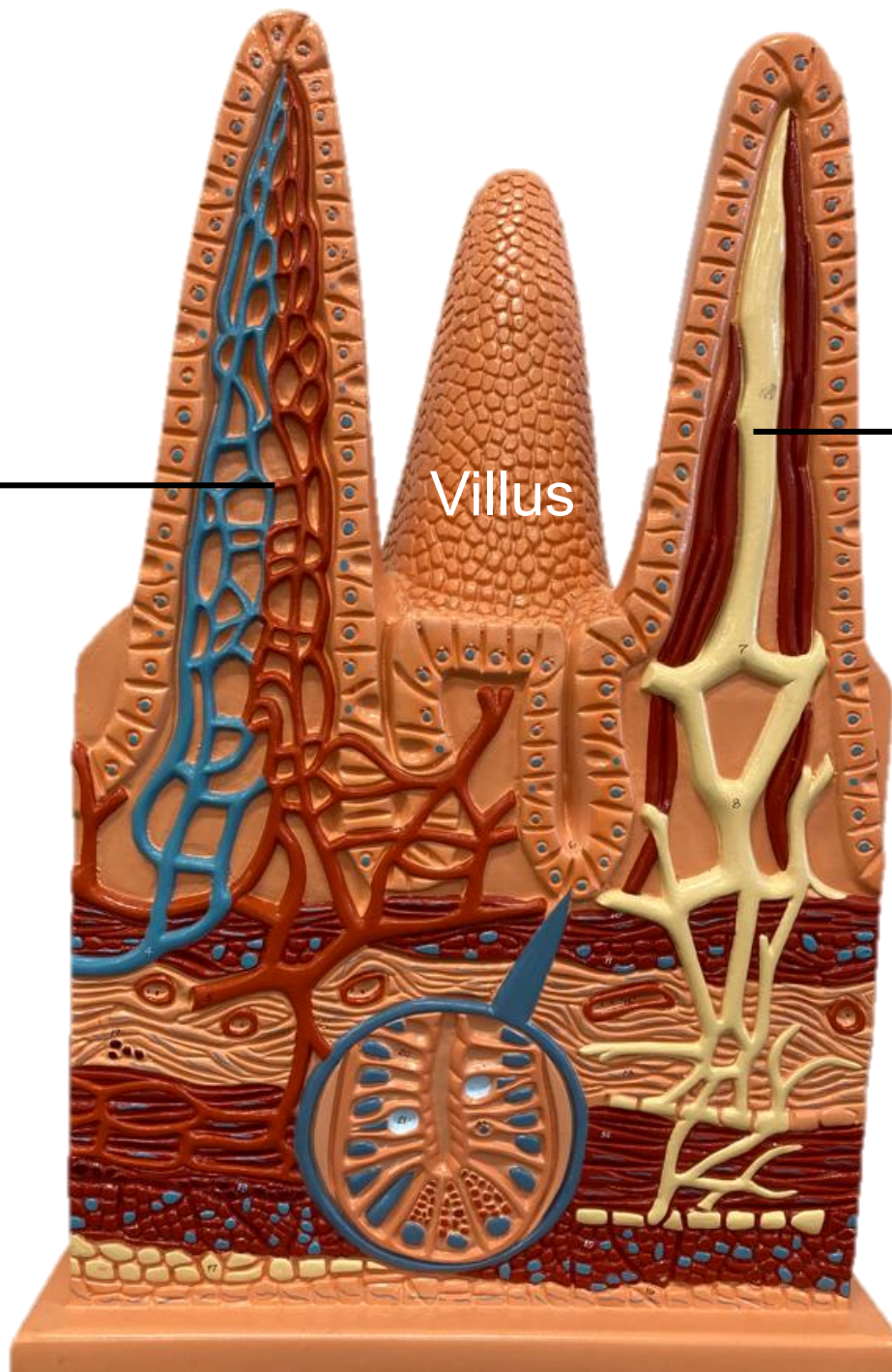

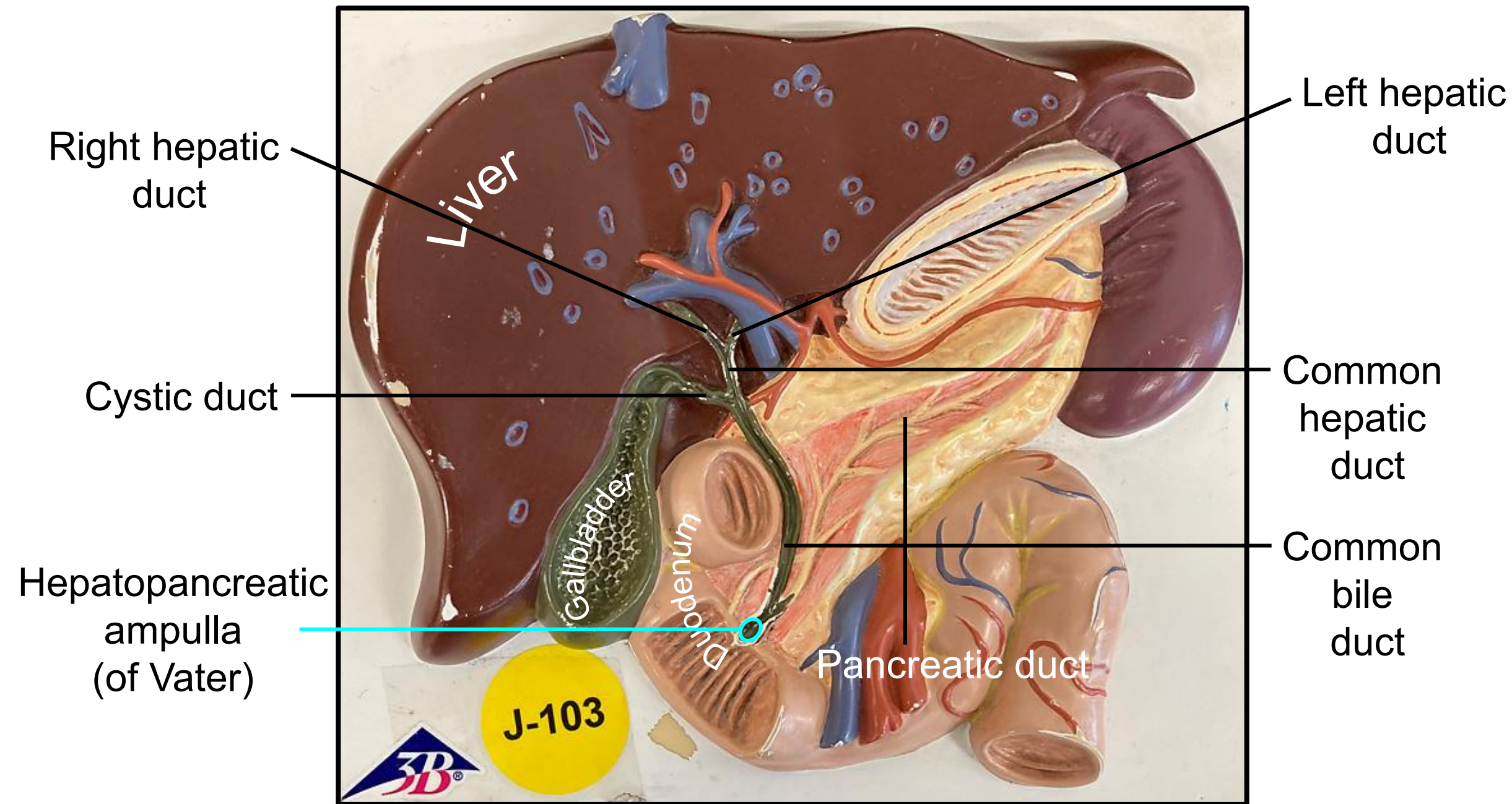

# Large Intestine and Associated Structures

Cecum

Ascending colon

Appendix

Transverse colon

Descending colon

Sigmoid colon



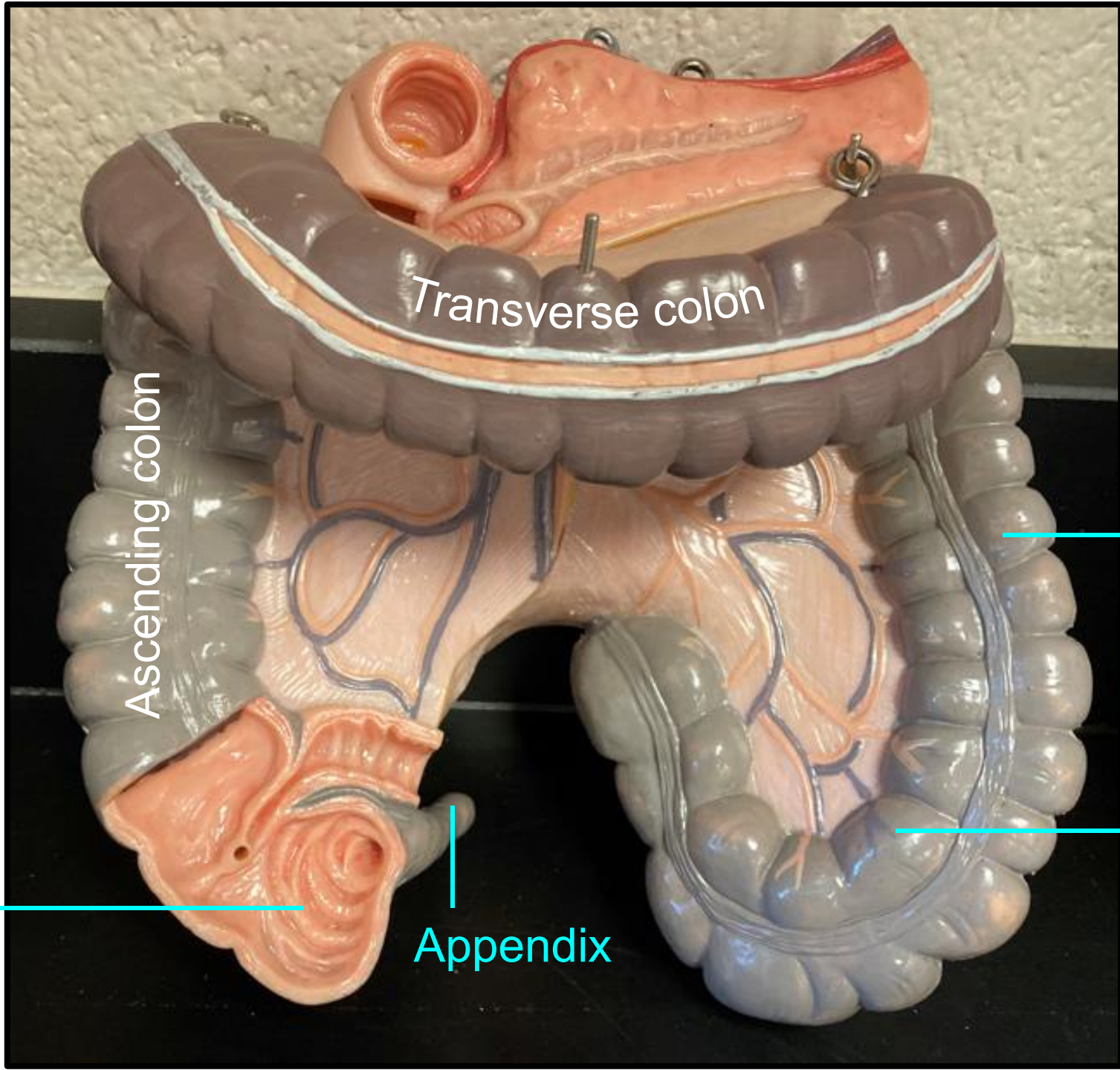

# Large Intestine and Associated Structures

